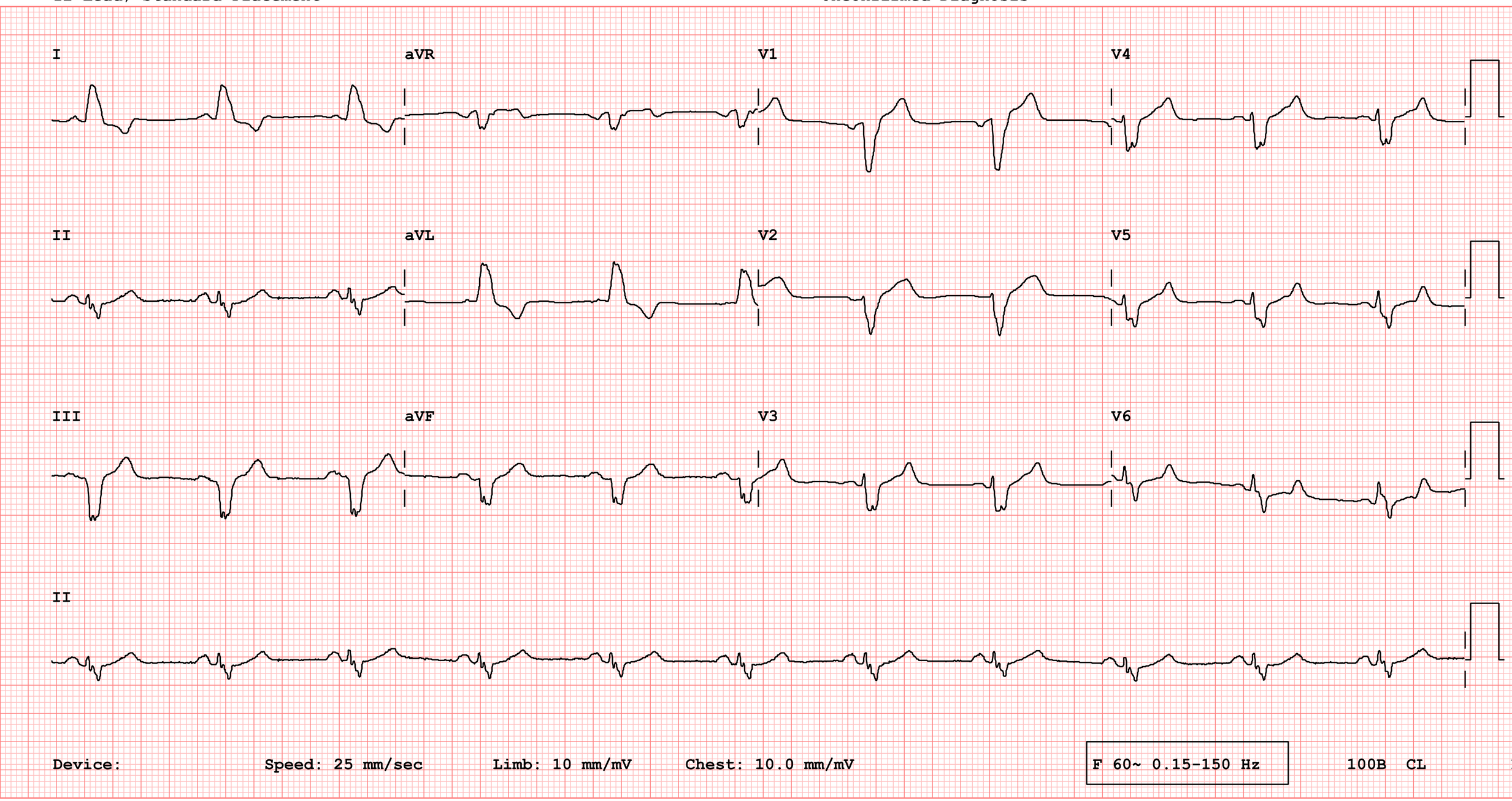
PINNINTI SRINIVAS RAO 18/01/2024 11:14:23

69 Years Male SRINIVASA HEART CENTRE,HNK,WGL.

| | | |
|---|---|---|
| Rate | 66 | . SINUS RHYTHM.....normal P axis, V-rate 50- 99 |
| RR | 909 | . PROBABLE LEFT ATRIAL ENLARGEMENT.....P >50mS, <-0.10mV V1 |
| PR | 137 | . LEFT BUNDLE BRANCH BLOCK.....QRSd>120, broad/notched R |
| QRSD | 146 | . BASELINE WANDER IN LEAD(S) V2,V6 |
| QT | 413 | |
| QTcB | 433 | |
| QTcF | 426 | |
| --AXIS-- | | |
| P | 60 | |
| QRS | -37 | |
| T | 111 | |

- ABNORMAL ECG -

12 Lead; Standard Placement Unconfirmed Diagnosis




Device: Speed: 25 mm/sec Limb: 10 mm/mV Chest: 10.0 mm/mV F 60~ 0.15-150 Hz 100B CL P?